

GLOBAL JOURNAL OF MEDICAL RESEARCH: F Diseases

Volume 18 Issue 2 Version 1.0 Year 2018

Type: Double Blind Peer Reviewed International Research Journal

Publisher: Global Journals

Online ISSN: 2249-4618 & Print ISSN: 0975-5888

Early Involvement by Extra-Pulmonary Sarcoidosis Presenting with Epigastric Pain

By Raja Chandra Chakinala, MD Shantanu Solanki, MD Khwaja F. Haq, MD Dana Berg, MD & Edward Lebovics MD

University of Medical Science

Abstract- Gastrointestinal sarcoidosis leads to the formation of non-caseating granulomas in any GI-related organ. Overt presentation is rare, with subclinical involvement of the GI tract estimated to be higher. The diagnosis of GI sarcoidosis depends on clinical manifestations of the disease, and when possible, histology demonstrating characteristic non-caseating granumolas. Diseases capable of producing a similar clinical and/or histological picture must be excluded. Herein, we report a case of a patient with pulmonary sarcoidosis in remission, presenting with mild epigastric pain, and subsequently diagnosed with biopsy-proven gastric sarcoidosis..

Keywords: sarcoidosis, GI sarcoidosis, extra-pulmonary sarcoidosis, gastrointestinal diseases.

GJMR-F Classification: NLMC Code: WG 269



Strictly as per the compliance and regulations of:



© 2018 Raja Chandra Chakinala, MD Shantanu Solanki, MD Khwaja F. Haq, MD Dana Berg, MD & Edward Lebovics MD. This is a research/review paper, distributed under the terms of the Creative Commons Attribution-Noncommercial 3.0 Unported License http://creativecommons.org/licenses/by-nc/3.0/), permitting all non-commercial use, distribution, and reproduction in any medium, provided the original work is properly cited.

Early Involvement by Extra-Pulmonary Sarcoidosis Presenting with Epigastric Pain

Raja Chandra Chakinala, MD a Shantanu Solanki, MD Khwaja F. Haq, MD Dana Berg, MD Chandra Chakinala, MD Chandra Chakinala, MD Chandra Chakinala, MD Khwaja F. Haq, MD Dana Berg, MD Chandra Chakinala, MD & Edward Lebovics MD^{*}

Abstract- Gastrointestinal sarcoidosis leads to the formation of non-caseating granulomas in any GI-related organ. Overt presentation is rare, with subclinical involvement of the GI tract estimated to be higher. The diagnosis of GI sarcoidosis depends on clinical manifestations of the disease, and when possible, histology demonstrating characteristic non-caseating granumolas. Diseases capable of producing a similar clinical and/or histological picture must be excluded. Herein, we report a case of a patient with pulmonary sarcoidosis in remission, presenting with mild epigastric pain, and subsequently diagnosed with biopsy-proven gastric sarcoidosis.

Keywords: sarcoidosis, GI sarcoidosis, extra-pulmonary sarcoidosis, gastrointestinal diseases.

I. Introduction

arcoidosis is a well-known multisystem disease characterized by non-caseating granulomas.1 Of those with extra-pulmonary involvement, the heart, lymphatic system, eyes and skin are the most frequently affected organ systems.² While gastrointestinal (GI) involvement is extremely rare with an incidence of <1%, the stomach remains the most common site of involvement.^{1,3} These cases of GI sarcoidosis are difficult to diagnose in that they are often clinically silent, and symptomatic in only 0.9% of patients.^{3,4,11}

CASE REPORT II.

A 41-year-old African American woman with known pulmonary sarcoidosis (in remission) presented to the ED complaining of epigastric pain for 5 days. She had previously been treated with prednisone, which was discontinued 8 years ago due to adverse side effects. She was doing well over the last several years off steroid treatment. However, over the last one-month prior to presentation, she did endorse a 10-lb weight loss, which she felt was "partly intentional," and ultimately presented due to the epigastric pain. She denies any nausea or vomitina.

Author α σ: Resident Physician Medicine New York Medical College, Westchester Medical Center. e-mail: rajachandra@gmail.com

Author p: Chief Medical Resident Medicine New York Medical College, Westchester Medical Center.

Author ω: Gastroenterology Fellow Division of Gastroenterology and Hepatobiliary Diseases New York Medical College, Westchester Medical Center.

Author ¥: Attending Physician Division of Gastroenterology and Hepatobiliary Diseases New York Medical College, Westchester Medical Center. e-mail: edward.lebovics@wmchealth.org

On encounter, the patient had normal vitals, with physical exam notable for mild epigastric tenderness on deep palpation, along with erythema nodosum of the lower extremities. There was no evidence of hepatic or splenic enlargement. Laboratory findings were significant for creatinine of 2.17 mg/dL, calcium 10.2 mg/dL, amylase 1583 U/L, lipase 89 U/L, alkaline phosphatase 171 U/L, C - reactive protein (CRP) 4.9 mg/dL, and angiotensin converting enzyme (ACE) 72 U/L.

A computed tomography (CT) scan of the abdomen showed no evidence of pancreatitis or gastric Malignancy but hiahliahted the presence retroperitoneal lvmpha denopathy. Abdominal ultrasound with doppler revealed hepatic steatosis with no dilation of the bile ducts or cholelithiasis. Esophagogastroduodenoscopy (EGD) demonstrated moderate gastritis in the gastric body, antrum, and fundus, with no evidence of any ulceration or mass (Figure 1).

Multiple biopsies were taken from the stomach and normal appearing duodenum, which ultimately revealed focal ill-formed granulomas and few giant cells with calcified material (Figure 2). These findings, per expert review, were consistent with early involvement by sarcoidosis.

During the hospital course, the patient was given IV hydration and a daily oral proton pump inhibitor (PPI), with gradual improvement of her epigastric pain. Within 3 days, her creatinine normalized, suggesting a pre-renal cause of acute kidney injury, likely from poor appetite and dehydration. Given her improvement on a PPI and previous poor response to prednisone, the decision was made to hold off on steroid treatment. The patient's epigastric pain ultimately resolved and she was subsequently discharged on a PPI alone, with close follow up with gastroenterology.

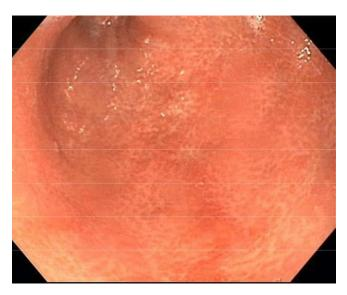

Figure 1: Esophagogastroduodenoscopy demonstrating gastric mucosa with mild erythematous changes

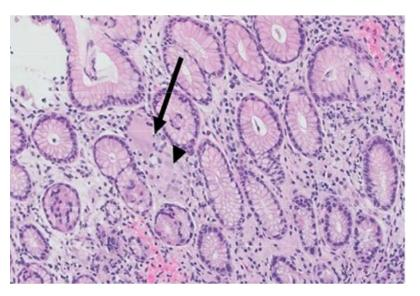

Figure 2: Gastric biopsy demonstrating fragments of gastric mucosa with mild chronic gastritis, focal ill-formed granulomas (arrow-head), and few giant cells (arrow)

III. Discussion

Sarcoidosis is an inflammatory condition characterized by the formation of non-caseating granulomas in response to an unknown trigger.5 It most commonly involves the pulmonary system, however, non-pulmonary systems such cardiac, gastrointestinal, reticulo-endothelial, ophthalmic, skin, and others, are commonly involved as well.6-8 African American women are the most frequently affected population, and have a higher incidence and prevalence of extra-pulmonary disease.9, 10, 12.

Gastrointestinal disease is seen in only 0.9-1.1% of patients with sarcoidosis.1,3 The small bowel is the least common GI site affected by sarcoidosis, while the stomach remains the most common site of GI-tract involvement.3,11,13,14 These cases of gastrointestinal sarcoidosis are often clinically silent. In those who are symptomatic, typical presentations include epigastric discomfort, and rarely, upper GI bleeding can be the presenting complaint.6,11,13,15,16 These findings were confirmed by Chinitz et al., in a review of 20 biopsyproven cases of symptomatic gastric sarcoidosis.17 The most prominent symptom in these patients included epigastric pain in 75% and GI tract bleeding in 25%.17 Less common but well described presentation includes ulcers, polyps, or local/diffuse inflammation.18 They can also result in catastrophic outcomes, such as fibrosis leading to pyloric obstruction or the development of a neoplasm.7.13.15.19

Diagnosis of gastric sarcoidosis is based upon the histologic evidence of non-caseating granulomas along with a compatible clinical history. The gastric mucosa on endoscopy can oftentimes appear normal; hence, multiple biopsies and microscopic examination, has become essential for diagnosis.7 The microscopic appearance of gastric sarcoidosis varies from small aggregations of epithelial histiocytes with or without multinucleate giant cells to large nodular or polypoid aggregates of granulomas.19 Caution is necessary while arriving at a diagnosis of GI sarcoidosis solely on the basis of microscopic exam, as a collection of epitheloid cells may form as a reaction to non-specific agents.20 Additionally, other granulomatous diseases, including Crohn's disease, Whipple's disease, reaction to malignancy, tuberculosis, histoplasmosis, syphilis, need to excluded as well.

Compared to sarcoidosis of the heart, nervous system and eye, where there is a clear role for corticosteroid use, the role of steroids in treating gastric sarcoid is less apparent.1,3,21 The decision to treat with steroids is largely based upon the severity of symptoms. In symptomatic patients steroids are the first line treatment of choice, and anti-acid therapy can be used as an alternative in less severe cases.13,18 Most patients respond well to steroids, and disease-modifying anti-rheumatic drugs are used for steroid refractory patients.7 Further studies are needed to fully assess the efficacy of corticosteroids in treating patients with GI sarcoidosis.

Given our patient's previous poor response to steroids, and her improvement in GI symptoms while on a PPI, we discharged our patient on a PPI alone. Whether she will need other immunosuppressive or surgical treatment will be based on the evolution of her symptoms on follow up.

Our case underscores the importance of considering gastrointestinal involvement of sarcoid in patients with a known history of sarcoidosis presenting with typical or unusual GI complaints. Individuals with organ-specific sarcoidosis, whether active or in remission, are still at risk for other organ manifestations of the disease. Clinical manifestations together with endoscopic biopsies remain pivotal for establishing a diagnosis, and allowing for appropriate directed management. Further studies are necessary to dictate standard treatment modalities for these patients with rare gastric manifestations of sarcoidosis.

References Références Referencias

- Statement on Sarcoidosis. Am J Respir Crit Care 160(2):736-755. Med. 1999; Doi: 10.1164/ ajrccm.160.2.ats4-99.
- Takada K, Ina Y, Noda M, Sato T, Yamamoto M, Morishita M. The clinical course and prognosis of patients with severe, moderate or mild sarcoidosis. J Clin Epidemiol. 1993; 46(4):359-366. Doi: 10. 1016/0895-4356(93)90150-Y
- Shkolnik LE, Shin RD, Brabeck DM, Rothman RD. Symptomatic gastric sarcoidosisin a patient with

- pulmonary sarcoidosis in remission. BMJ Case Rep. 2012 Jul13; 2012. Pie: bcr2012006559. Doi: 10. 1136/bcr-2012-006559.
- 4. Liang DB, Price JC, Ahmed H, Farmer N, Montgomery EA, Giday SA. Gastric Sarcoidosis: Case Report and Literature Review. J Natl Med Assoc. 2010; 102(4):348-352. Doi: 10.1016/S0027-9684(15)30608-8.
- Bresnitz EA, Strom BL. Epidemiology of sarcoidosis. Epidemiol Rev. 1983; 5:124-156.
- Akinyemi E, Rohewal U, Tangorra M, Abdullah M. Gastric sarcoidosis. J Natl Med Assoc. 2006; 98(6):948.
- 7. Afshar K, BoydKing A, Sharma OP, Shigemitsu H. Gastric Sarcoidosis and Review of the Literature. J Natl Med Assoc. 2010; 102(5):419-422. 10.1016/S0027-9684(15)30577-0.
- Rizzato G, Tinelli C. Unusual Presentation of Sarcoidosis. Respiration. 2005; 72(1):3-6. doi:10.1159/000083392.
- Cozier YC, Berman JS, Palmer JR, Boggs DA, Serlin DM, Rosenberg L. Sarcoidosis in Black Women in the United States. Chest. 2011; 139(1):144-150. Doi:10.1378/chest.10-0413.
- 10. Rybicki BA, Major M, Popovich J Jr, Maliarik MJ, lannuzzi MC. Racial differences in sarcoidosis incidence: a 5-year study in a health maintenance organization. Am J Epidemiol. 1997; 145(3):234.
- 11. Dulai PS, Rothstein RI. Disseminated Sarcoidosis Presenting as Granulomatous Gastritis: A Clinical Review of the Gastrointestinal and Hepatic Manifestations of Sarcoidosis. J Clin Gastroenterol. 2012; 46(5): 367-374. Doi: 10.1097/ 0b013e318247106b.
- 12. Coquart N, Cadelis G, Tressières B, Cordel N. Epidemiology of sarcoidosis in Afro-Caribbean people: A 7-year retrospective study in Guadeloupe. Int JDermatol. 2015 Feb; 54(2):188-92. Doi: 10. 1111/ijd.12633
- 13. Ebert EC, Kierson M, Hagspiel KD. Gastrointestinal and Hepatic Manifestations of Sarcoidosis. Am J Gastroenterol. 2008: 103(12):3184-3192. doi:10.1111/j.1572-0241.2008.02202.x.
- 14. Maàmouri N, Guellouz S, Ben Hariz F, Ketari S, Belkahla N, Ouerghi H, Chelly-Enneifer I, Chouaib S, Moncef Zitouna Μ, Ben Mami [Gastrointestinalsarcoidosis]. Rev Med Interne. 2010 Apr; 31(4):262-7. doi: 10. 1016/ j.revmed.2009. 12.003.
- 15. Scott NM, Smith VM, Cox PA, Palmer ED. Sarcoid and sarcoid-like granulomas of the stomach: A Clinical Evaluation. AMA Arch Intern Med. 1953; 92(5):741-749. Doi: 10.1001/ archinte, 1953. 00240230141012.
- 16. Munker M. Sharma OP. Fatal aastrointestinal haemorrhage in sarcoidosis: а previously unreported occurrence. Sarcoidosis. 1987; 4(1):55.

- 17. Chinitz MA, Brandt LJ, Frank MS, Frager D, Sablay L. Symptomatic sarcoidosis of the stomach. Dig Dis 1985: 30(7):682-688. Doi: Sci. 10.1007 /BF01308419.
- 18. Tokala H, Polsani K, Kalavakunta JK. Gastric sarcoidosis: a rare clinical presentation. Case Rep Gastrointest Med. 2013; 2013:260704. Doi: 10.1155/2013/260704.
- 19. Farman J, Ramirez G, Rybak B, Lebwohl O, Semrad C, Rotterdam H. Gastric sarcoidosis. Abdom Imaging.1997; 22(3):248-252. Doi: 10. 1007/ s002619900182.
- 20. Longcope WT, Preiman DG. A Study of Sarcoidosis: Based on a Combined Investigation of 160 Case's including 30 Autopsies from the Johns Hopkins Hospital and Massachusetts General Hospital. Medicine (Baltimore). 1952; 31(1).
- 21. Martin WJ, Iannuzzi MC, Gail DB, Peavy HH. Future Directions in Sarcoidosis Research. Am J Respir Crit Care Med. 2004; 170(5):567-571. Doi: 10.1164/ rccm.200308-1073WS.