

GLOBAL JOURNAL OF MEDICAL RESEARCH: J DENTISTRY & OTOLARYNGOLOGY

Volume 19 Issue 5 Version 1.0 Year 2019

Type: Double Blind Peer Reviewed International Research Journal

Publisher: Global Journals

Online ISSN: 2249-4618 & Print ISSN: 0975-5888

Copaiba Oral Hydrogel for Oral Mucositis Control - Search Note

By Aurora Karla de Lacerda Vidal, Mayara Larissa Moura de Souza, Thuanny Silva de Macêdo, Maria Cecília Freire de Melo, Juliana Oliveira Cavalcante, Maria Gabriela Cavalcanti de Araújo, Bartolomeu Cavalcanti de Melo Júnior, Fátima Cristina Mendes Matos, Thiers Araújo Campos, Whanderson Falcão dos Santos, Hernane da Silva Barud, Giovanna Machado, Janaína Viana de Melo, Ana Paula Pimentel Cassilhas & Teresinha Gonçalves da Silva

University of Pernambuco - ICB /UPE

Abstract- Oral mucositis is a common and debilitating consequence of cancer patients undergoing antineoplastic treatment. There is no consensus on the most appropriate treatment for this condition. The best protocol to use should consider each patient's specific needs and cost-effectiveness of treatment. Copaiba oil is a low-cost herbal medicine with scientifically proven anti-inflammatory, bactericidal, antitumor, and healing action.

Keywords: copaiba, dentistry, oncology, oral care, oral mucositis.

GJMR-J Classification: NLMC Code: WU 600



Strictly as per the compliance and regulations of:



© 2019. Aurora Karla de Lacerda Vidal, Mayara Larissa Moura de Souza, Thuanny Silva de Macêdo, Maria Cecília Freire de Melo, Juliana Oliveira Cavalcante, Maria Gabriela Cavalcanti de Araújo, Bartolomeu Cavalcanti de Melo Júnior, Fátima Cristina Mendes Matos, Thiers Araújo Campos, Whanderson Falcão dos Santos, Hernane da Silva Barud, Giovanna Machado, Janaína Viana de Melo, Ana Paula Pimentel Cassilhas & Teresinha Gonçalves da Silva. This is a research/ review paper, distributed under the terms of the Creative Commons Attribution-Noncommercial 3.0 Unported License http://creativecommons.org/licenses/by-nc/3.0/), permitting all non-commercial use, distribution, and reproduction in any medium, provided the original work is properly cited.

Copaiba Oral Hydrogel for Oral Mucositis Control - Search Note

Aurora Karla de Lacerda Vidal ^a, Mayara Larissa Moura de Souza ^a, Thuanny Silva de Macêdo ^a, Maria Cecília Freire de Melo ^a, Juliana Oliveira Cavalcante ^a, Maria Gabriela Cavalcanti de Araújo ^a, Bartolomeu Cavalcanti de Melo Júnior ^a, Fátima Cristina Mendes Matos ^a, Thiers Araújo Campos ^a, Whanderson Falcão dos Santos ^a, Hernane da Silva Barud ^a, Giovanna Machado ^a, Janaína Viana de Melo ^a, Ana Paula Pimentel Cassilhas ^a & Teresinha Gonçalves da Silva ^a

Abstract- Oral mucositis is a common and debilitating consequence of cancer patients undergoing antineoplastic treatment. There is no consensus on the most appropriate treatment for this condition. The best protocol to use should

Author α ρ § Θ €: Dental Surgeon, Oral Pathologist, Adjunct Professor Regent of the General Pathological Processes Discipline from the Institute of Biological Sciences of the University of Pernambuco - ICB / UPE. Head of the Oncology Center Dental Service of the Oswaldo Cruz University Hospital, University of Pernambuco - CEON/HUOC/UPE. Coordinator of the Hospital Dentistry Residency Program focusing on Oncology of the University of Pernambuco - ICB / HUOC/UPE. Recife (PE), Brazil. e-mail: aurorakarla@gmail.com

Author o: Dental surgeon, Resident in Hospital Dentistry focusing on Oncology of the University of Pernambuco ICB/HUOC/UPE. Recife (PE), Brazil. e-mail: mayara.mourasouza@gmail.com

Author p @ ¥ §: Dental surgeon, Former Resident in Hospital Dentistry focusing on Oncology, University of Pernambuco ICB/HUOC/UPE. Master's student in Clinical Dentistry, Federal University of Pernambuco -UFPE. Recife (PE), Brazil. e-mails: thuannymacedo16@gmail.com, mceciliafreire@hotmail.com, ulianacavalcante_@hotmail.com, gabryellapardo@hotmail.com

Author χ v: Head and Neck Surgeon, Head and Neck Surgery Service, Center for Oncology, University Hospital Oswaldo Cruz, University of Pernambuco - CEON/HUOC/UPE. Recife (PE), Brazil.

e-mails: lbmelo@bol.com.br, fcmmatos@hotmail.com

Author Θ : Biologist with PhD in Biological Sciences at Federal University of Pernambuco (UFPE). Teacher at Estácio Campus Abdias Group - Recife / PE. Recife (PE), Brazil. e-mail: thiers ac@yahoo.com.br.

Author ζ : Collaborating biologist at the Northeast Technology Center (CETENE), BFT / FACEPE fellow. Recife (PE), Brazil. e-mail: whanderson.falcao@gmail.com

Author £: Chemist with PhD in Chemistry at Paulista State University Júlio de Mesquita Filho - UNESP. Professor and research associate at the University of Araraquara (UNIARA), and coordinator of the Biopolymers and Materials Laboratory (BIOPOLMAT) of UNIARA. Araraquara (SP), Brazil. e-mail: hernane.barud@gmail.com

Author €: Chemistry with PhD in Materials Science from the Federal University of Rio Grande do Sul (UFRGS). Researcher at the Center for Strategic Technology of the Northeast (CETENE), CNPq Level 1C Research Productivity Fellow. Recife (PE), Brazil.

e-mail: giovanna@cetene.gov.br

Author F: Biologist with PhD in Public Health from the Aggeu Magalhães Research Center / FIOCRUZ. UniFBV/WYDEN teacher. Recife (PE), Brazil. e-mail: j.vianademelo@gmail.com.

Author & Biologist with PhD in Biological Sciences at Federal University of Pernambuco (UFPE). Professor assigned to the Institute of Biological Sciences, University of Pernambuco (ICB / UPE). Recife (PE), Brazil. e-mail: pcassilhas@gmail.com.

Author 6: Pharmacist, Post-doctorate in Experimental Cancerology at the Federal University of Pernambuco (UFPE). Associate Professor, Department of Antibiotics (UFPE) and coordinating researcher at the Pharmacotoxicological Prospecting Laboratory of Bioactive Products (BIOFARMATOX). Recife (PE), Brazil. e-mail: teresinha100@gmail.com consider each patient's specific needs and cost-effectiveness of treatment. Copaiba oil is a low-cost herbal medicine with scientifically proven anti-inflammatory, bactericidal, antitumor, and healing action. So, from this reality, this unpublished study set out to create and verify the efficacy of a Copaiba-based Oral Hydrogel in the control of chemo and radio induced oral mucositis, compared with the use of Low Power Laser and the Standard Operating Protocol of Oral Care. The study was developed at a referral center for cancer treatment, where it was possible to identify the good acceptance of the three methods used. The data obtained are under analysis. This previous note intends to report a clinical case in which the positive relationship between good oral hygiene and reduction of acute complications of head and neck radiotherapy in the stomatognathic system was verified when the patient is under specialized dental care.

Keywords: copaiba, dentistry, oncology, oral care, oral mucositis.

I. Introduction

he use of medicinal plants and their extracts has been studied and used for medicinal purposes and can be said to have been born with humanity. Evidence of this use has been found in older civilizations and is considered one of the most remote practices used by humans to cure, prevent and treat diseases, serving as an important source of biologically active compounds^{1,2}.

A increased interest in the use of medicinal plants and their extracts in therapy has been observed and, under certain circumstances, constitutes an aid in primary health care and a therapeutic complement, compatible with conventional medicine². Among the medicinal plants, we can highlight the Copaiba that has been arousing the interest of the scientific community because of its therapeutic possibilities.

The copaiba is a common tree in Latin America and West Africa, which can be found in Brazil in the Southeast, Midwest, and Amazon. Such plants come to live about 400 years, reach a height between 25 and 40 meters. From the tree of copaiba, an oil-resin is extracted, of color that varies from golden yellow to brown, depending on the species. This oil-resin is used since the arrival of the Portuguese to Brazil in traditional folk and forestry medicine for various purposes, and

today is one of the most relevant Amazonian natural products marketed and exported to the United States, France, Germany and England³.

The chemical structure of the oil-resin constituents, as well as the oil obtained from the seeds, is formed by various diterpenes, sesquiterpenes and polylactic acid responsible for the analgesic, antiinflammatory, antiseptic and healing effect⁴. According to the literature, a variety of therapeutic properties associated with the use of copaiba oil-resin are related in addition to those already mentioned, such as antiseptic, antibacterial, germicidal, antitumor, analgesic, diuretic and expectorant action³.

Oral mucositis (OM), characterized by acute inflammation of the oral mucosa seen in immune compromised patients, is a common and debilitating consequence of cancer patients undergoing high doses of chemotherapy or radiotherapy in the head and neck region. Radiation is a very effective therapy and can be an alternative to surgical treatment or a valuable adjunctive modality for surgery and chemotherapy in loco regional treatment and control of head and neck cancer. However, besides acting on tumor cells, radiation-induced tissue ionization is capable of causing very harmful damage to the stomatognathic system^{5,6}.

These patients may have decreased oral functions such as swallowing, speaking, and chewing, which impairs their quality of life. Also, oral mucositis is a gateway to opportunistic microorganisms, increasing the risk of morbidity and mortality in these patients⁵. Several disadvantages may result in increased length of stay or hospitalization, as well as burdening treatment costs⁶.

Although therapy in the treatment of OM has shown to be supportive and palliative, there is still no consensus on the most appropriate treatment⁷⁻⁹. The use of low power laser (LPL) has a preventive and curative nature to treat injuries caused by OM, and several studies show its benefits for the treatment of these injuries⁶. Its effect is related to tissue biomodulation that results in decreased damage, repair, and analgesic effect⁵.

Despite the various therapeutic possibilities available, the best protocol to be used should consider the specific needs of each patient and the cost-benefit ratio⁸⁻¹⁰. So, from this reality, this unpublished study proposed to create and test the Copaíba-based Oral Hydrogel, after approval of the project by the Research Ethics Committee (Approval Protocol: 2.143.119) whose partial result is exemplified below in this case report.

H. Case Description

The Copaiba Oral Hydrogel with bacterial cellulose membranes (MCB) ground with a magnetic stirrer in aqueous medium is a innovative product. The prepare of formulations included mixing the reagents by a mechanical stirrer. We cannot describe the reagents as the formula is under patent. The final product has the consistency of hydrogel for oral use with a production of 50g and 100g. (Figure 1)

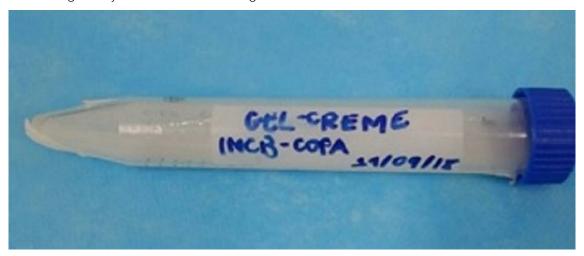

Figure 1: Presentation of Copaiba-based Oral Hydrogel.

The study is a randomized clinical trial¹¹. The sample consisted of 60 individuals (male and female), aged at 18 years or older, diagnosed with solid or hematological malignant neoplasia and under chemotherapy and/or radiotherapy treatment, the latter in the head and neck region. The study took place at a referral center for cancer treatment. All participants signed the Informed Consent Form, thus allowing the

use, after random drawing, of one of the three methods used in this study: a) Standard Operating Protocol of Oral Care (POP -Oral); b) POP-Oral + LPL; c) POP-Oral + Copaiba Oral Hydrogel for prevention and treatment of OM. The data obtained are under analysis.

Since there are no objective, practical methods of pain measurement, this information was obtained through scales¹². Thus, the Numerical Pain Scale (0-10) consisting of a ruler divided into eleven equal parts, successively numbered from 0 to 10, was applied. The patient had to identify the correlation between the intensity of his pain and a numerical score, where 0 corresponds to "no pain" and 10 to "maximum pain" ¹³.

The World Health Organization (WHO) Classification was used to record OM, where grade 0 means no mucositis; grade I presence of erythema; grade II presence of erythema, edema, and painful ulcer; grade III severe oral ulceration; and grade IV patients require enteral or parenteral nutritional support^{6,14-16}.

Aiming to anticipate and share the findings of this unpublished study, we described in the following case report the use of POP-Oral and the topical application of Copaiba-based Oral Hydrogel used to control radio-induced grade II MO presented by the patient. The participant signed the Informed Consent Form, consenting to the disclosure of her case for academic purposes.

BMJ, female, 77 years old, illiterate, stable union, mother of 8 children, farmer. She smoked for about 70 years, ten cigarettes a day, and quit smoking in March 2018 after the diagnosis of oral cancer. She sought the Head and Neck service of the Oncology Center, presenting ulcerated lesion on the left border of the tongue for about one year. After the biopsy and histopathological analysis (AP 191438), the diagnosis concluded for moderately differentiated invasive squamous cell carcinoma (histological grade 2), pathological staging ptT3, T2N0M0.

The treatment proposed by the medical team for the case was oncologic surgery, with partial glossectomy performed in April 2018, plus association with exclusive radiotherapy. BMJ protocol consisted of

6MV nominal energy photons generated with MEVATRON linear particle accelerator. Tumor Dose/Day: 200cGy and Total Tumor Dose: 7.000cGy, from 01/11/2018 to 28/12/2018. Before the beginning of radiotherapy, BMJ went to the dentistry service for oral adequacy.

The intraoral clinical examination showed bad oral hygiene, the presence of dental caries, and chronic periodontitis with marked mobility in all teeth present. Panoramic radiography of the jaws helped to complete the analysis, planning, and correct adequacy of the oral cavity. Multiple dental extractions were necessary to remove all compromised dental elements and root remnants, to minimize the side effects of radiotherapy.

It was instituted The Standard Oral Care Protocol (POP-Oral) for edentulous individuals, using a toothbrush with a small head and soft bristles, non-abrasive toothpaste, mouthwash with sodium bicarbonate solution (8/8h), mouthwash with oral nystatin solution (100,000 IU) four times a day and topical application of vitamin E (oily) 12/12h. Also, after signing the Consent and Authorization Form for the use of Copaiba Oral Hydrogel, it was used through mouthwash twice a week, once a day, throughout the radiotherapy treatment (Figure 2B).

At each consultation, the researchers applied the Numerical Pain Scale before topical application and mouthwash with the copaiba hydrogel. In the 18th session of radiotherapy, BMJ reported pain corresponding to grade 5 on the pain scale (Figure2A) and managed to reach the absence of pain symptoms, identified as grade 0, after the third session of topical application in the ulcer and mouthwash with the Copaiba-based hydrogel (Figure 2C).

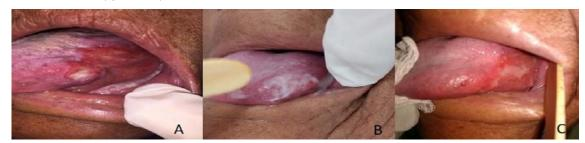

Figure 2: 2A: Clinical aspect of grade II OM presented at the 18th session of radiotherapy with pain complaint corresponding to grade 5, on the numerical pain scale. 2B: Topical application of copaiba-based oral hydrogel for later mouthwash. 2C: Clinical aspect of grade II OM in regression and control phase after the third session of topical application and mouth wash with Copaíba-based Hydrogel, with no pain symptoms, identified as grade 0, on numerical pain scale.

BMJ underwent weekly follow-up, and as can be seen in the last week of radiotherapy treatment, BMJ presented asymptomatic integral oral mucosa (Figure 3). BMJ is lucid, conscious, oriented, and very collaborative.

BMJ presented good tolerance to side effects of radiotherapy, developing throughout the treatment

episodes of xerostomia and MO grade II (WHO scale) ^{6,14,15,16}. BMJ is currently undergoing an oral rehabilitation phase (removable total denture) and is being followed up by a multidisciplinary team.

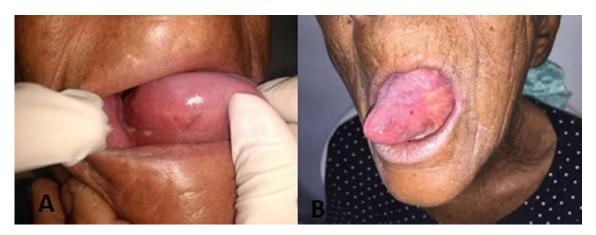

Figure 3 (A and B): Clinical aspect of the oral mucosa in the last week of radiotherapy treatment, showing recovered mucosa and absence of painful symptoms.

Ш. DISCUSSION

Innovation in cancer treatment resulted in increased survival, as well as changes in the incidence, nature, and severity of oral complications, affecting the quality of life of these individuals. Thus, the need for dental follow-up of these patients has become increasingly recognized, in addition to establishing specific oral care for them, aiming to ensure their oral health and general well-being¹⁷.

Since a lack of a balanced diet, poor oral hygiene, the presence of fractured teeth or defective restorations, root remnants, periodontal disease or poorly adjusted prostheses can all contribute to the development of local or systemic infections, it is consensus in the literature that dental treatment before the beginning of radiotherapy, as reported in this clinical case, optimizes antineoplastic protocol avoiding interruptions during its application and improving patients' quality of life^{16,17,18}.

Corroborating the clinical case described in this article, the study developed by Brennan 18, evaluated the level dental disease prior to radiotherapy. Based on dental examination, 163 (49.5%) of the participants had recommended dental treatment before radiotherapy, with dental cleaning in 137 (41.5%); recommended extractions in 116 (35.3%); a new dental restoration or replacement of a restoration in 82 (25%); pre-prosthetic surgery in 21 (6.4%); and endodontic therapy in 8 (2%).

Therefore, teeth with a poor prognosis, as in the case of advanced periodontal disease, high rate of dental caries, poor oral hygiene, need for endodontic treatment, or extensive restorations, have an indication of extraction, as described and performed in the clinical case of this article. The necessary extractions should be performed at least 14 to 21 days before the beginning of radiotherapy, in an atraumatic manner, eliminating bone spicules, with primary closure of the surgical wound and without soft tissue tension to promote rapid and complete healing¹⁶.

Oral mucositis (MO) is an acutely painful inflammation that has age, oral hygiene, renal function, genetic factors, previous antineoplastic treatment, among others, as risk factors linked to the patient; whereas, the dose of chemotherapy and radiotherapy, the chemotherapy used, and the mode of application are factors related to therapy⁵.

The routine eating behavior that was a habit in the life of these patients undergoes radical changes. Painful symptoms and difficulty in swallowing food cause extreme discomfort in patients with mucositis lesions, which makes eating difficult. Besides, the taste of food is altered as a result of head and neck radiotherapy and the use of chemotherapeutic agents and discourage eating. As the lesions evolve, they increase the sensation of pain and discomfort within the oral cavity and, as a result of these clinical manifestations, the patient opts to use pasty or liquid food. This complication may result in increased length of stay or hospitalization, as well as burdening treatment costs⁶.

The severity of mucositis lesions interferes with the systemic treatment of the individual since the degree of morbidity is high and may lead to the suspension of antineoplastic therapy. In this context, mucositis classifications are of fundamental importance, as they are instruments for assessing the success or failure of a given therapy^{11,19,20}.

The most commonly used scale to evaluate and measure oral mucositis is recommended by WHO, which classifies the OM in four degrees^{6,14,15} as described in this article, in the methodology item. This case report demonstrates an OM grade II, which is characterized by the presence of ulcers, pain, but the patient still maintains oral feeding.

As demonstrated in the report of this clinical case, it is essential to establish before the cancer treatment a clinical and surgical dental treatment plan, when these needs are diagnosed in the initial dental evaluation, aiming to promote oral health as a fundamental role, enabling to minimize the risk of sequelae, as is the case with MO^{9,16-18}.

Also, for control of OM and other complications such as dehydration, cachexia, and infections^{7,15}, prophylactic approaches are indicated, as awareness for the improvement of oral hygiene, and adoption of POP-Oral as demonstrated in this case report ²¹. With regular oral care, it is possible to reduce the influence of oral bacterial flora, pain symptoms, and bleeding related to anticancer therapy and prevent soft tissue infections, which may promote systemic sequelae. Also, maintaining oral hygiene reduces the risk of dental complications, including caries and gingivitis^{7,9,16,17}.

Still, the management of OM often recommends the use of chamomile, betamethasone, benzydamine, acetylsalicylic acid, lidocaine, polymyxin E, lozenges, tobramycin, LBP and cryotherapy, among others, as therapeutic resources¹⁵.In this study, Copaiba-based Hydrogel developed and used as a preventive and therapeutic form for OM was able to reduce the severity of mucositis degree and also oral pain, providing rapid relief, inflammation control, maintenance of mucosal integrity, better tissue repair and greater patient comfort.

In other words, POP-Oral²¹ associated with topical application and mouthwash with Copaíba-based Hydrogel showed a positive clinical and functional response, promoting excellent comfort and quality of life for patients under head and neck radiotherapy. Soon we will release data from the randomized controlled trial conducted.

Coupled with specific dental care, Copaiba Oral Hydrogel can represent a low cost and affordable possibility, and with anti-inflammatory and antimicrobial properties, corroborated in the literature, to be used as an alternative and effective method to control oral mucositis, considering the efficacy observed in this case report against radio-induced OM.

ACKNOWLEDGEMENTS

To patients and relatives, who agreed to use the copaiba hydrogel, allowing the development of this study. To CETENE for their support in the manufacture of the copaiba hydrogel for oral use. To the Secretariat of Health of the State of Pernambuco-SES/PE and Pernambuco State Science and Technology Support Foundation - BFT / FACEPE.

Financing

FINANCING Pernambuco State Health Secretariat - SES/PE (2016-2019).

Technician Fixing Grant of the Pernambuco State Science and Technology Support Foundation - BFT / FACEPE (Process number 0166-1.06/15).

Conflict of interest

The authors declare no conflicts of interests.

References Références Referencias

- Montes L V, Broseghini L P, Andreatta F S et al. Evidências para o uso da óleo-resina de copaíba na cicatrização de ferida – uma revisão sistemática. Natureza on line 2009; 7: 61- 67.
- Firmo WCA, Menezes VJM, Passos CEC et al. Contexto Histórico, uso popular e concepção científica sobre plantas medicinais. Cad Pesq 2011;18: 90-95.
- Pieri F A, Mussi M C, Moreira MAS. Óleo de copaíba (Copaifera sp.): histórico, extração, aplicações industriais e propriedades medicinais. Rev. bras. plantas med. 2009; 11: 465-472.
- Cavalacanti Neto A T, Arruda TEP, Arruda TTP et al. Análise comparativa entre o óleo-resina de copaíba e o digluconato de clorexidina no processo de cicatrização tecidual. Estudo histológico em dorso de ratos. Revista de Odontologia da UNESP 2005; 34: 107-112.
- 5. Campos L, Carvalho DLC, Castro J R et al. Laserterapia no tratamento da mucosite oral induzida por quimioterapia: relato de caso. *Rev Assoc Paul Cir Dent 2013;* 2: 102-106.
- 6. Spezzia S. Mucosite Oral. *J Oral Invest 2015;* 4: 14-18.
- 7. Vieira ACF, Lopes FF. Mucosite oral: efeito adverso da terapia antineoplásica. *Ci. Méd. Biol* 2006; 5: 268-274.
- Zadik Y, Arany P R, Fregnani E R et al. Systematic review of photobiomodulation for the management of oral mucositis in cancer patientes and clinical practice guidelines. Supportive Care in Cancer 2019; 27: 3969-3983.
- Hong CHL, Gueiros L A, Fulton J S et al. Systematic review of basic oral care for the management of oral mucositis incâncer patients and clinical practice guidelines. Supportive Care in Cancer 2019; 27: 3949-3967.
- Florentino ACA, Macedo D R, David E F et al. Tratamento da mucosite oral com laser de baixa potência: revisão sistemática de literatura. Rev. Ciênc. Méd 2015; 2: 85-92.
- Souza, R F. O que é um estudo clínico randomizado? Simpósio: Planejamento e Condução de Estudos Clínicos de Alta Evidência Científica, 2009; 1:3-8.
- 12. Yonger J, McCue R, Mackey S. Pain outcomes: a brief review of instruments and techniques. Curr Pain Headche Rep 2009; 13: 39-43.

^{*} Previous Postdoctoral Research Note by Profa. Dr. Aurora Karla de Lacerda Vidal under the guidance of Prof. Dr. Teresinha Gonçalves da Silva (UFPE), Co-guidance of Profa. Dr. Ana Paula Pimentel Cassilhas (ICB/UPE) and collaboration of the others co- authors.

- 13. Direção Geral da Saúde. A Dor com 5º sinal vital. Registro sistemático da intensidade da dor. Circular normativa No 09 /DGCG, 2003.
- 14. Wold Health Organization. Handbook for Reporting Results of Cancer Treatment. Geneva, Switzerland: 15-22.1979.
- 15. Bonan PRF, Lopes M A, Alvez F A et al. Aspectos clínicos, biológicos, histopatológicos e tratamentos propostos para a mucosite oral induzida por radioterapia: revisão da literatura. R. Bras. Cancerol. 2005; 51: 235-242.
- 16. Brasil. Ministério da Saúde. Secretaria de Atenção à Saúde. Instituto Nacional do Câncer. Serviço de Odontologia em Oncologia. Rotinas Internas do INCA. 2ª edição rev. amp. Rio de Janeiro: INCA, 2009. 44p.
- 17. Vidal AKL. Importância da Odontologia para o paciente oncológico. Oncologia: 1. abordagem Multidisciplinar. Recife: Carpe Diem; 2015: 775-788.
- 18. Brennan M T, Treister N S, Sollecito T P et. al. Dental disease prior to radiotherapy in head and neck cancer patients: clinical registry of dental outcomes in head and neck cancer patients (orarad). J Am Dent Assoc. 2017; 148: 868-877.
- 19. Marçon SPC; Lima FRG; Souza D M. Emergência Médica devido ao agravamento da mucosite oral durante quimioterapia: relato de caso. Rev Ciên Saúde 2016; 1:32-36.
- 20. Santos RCS, Dias R S, Giordani A J et al. Mucosite em pacientes portadores de câncer de cabeca e pescoço submetidos à radioquimioterapia. Rev Esc Enferm Usp 2011; 6: 1338-1344.
- 21. Vidal AKL. Protocolo Operacional Padrão de Cuidados Buco-Dentais (POP- Oral) para indivíduos sob terapia antineoplásica. Adaptado das Rotinas Internas do INCA (serviço de Odontologia). 2009. Nota Prévia (Original), 2012.